page: 204

Chapter 10: Psoriasis



last screen viewed back

next

picture

cause

basic lesion

Psoriasis Clinical aspects

Clinical aspects 10.1



alphabetical

picture

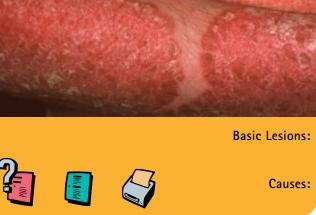

Psoriasis vulgaris Erythematous form

Very extensive psoriasis. Large confluent patches, mainly erythematous, covered in fine scales. 🕨

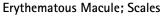

None specific



contents print

search

continued

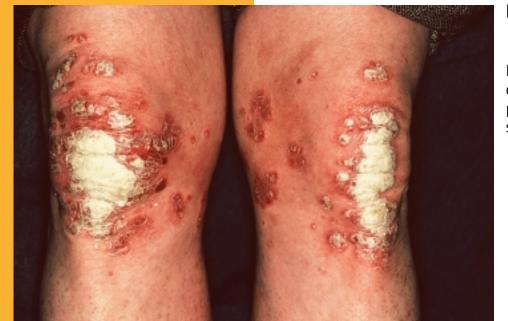

Psoriasis vulgaris Scaly erythematous form

Psoriasis on the knees. Well demarcated scaly erythematous patches. Thick white scales with a shiny micaceous appearance.

cause

picture





print

search contents

Basic Lesions:

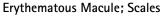



None specific Causes:

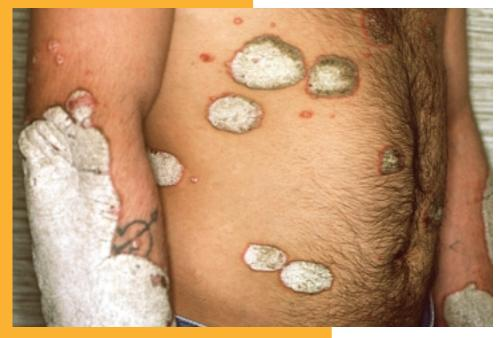

Psoriasis vulgaris Plaster-like psoriasis

Extended psoriatic lesions on the trunk and the arms. In the present case the scales, which are thick and adherent, mask the erythema which appears here and there like a thin border at the edge of the lesions. The appearance of the scales is such that they are often referred to as cretaceous psoriasis or, more picturesquely "plaster-like scales".

continued

picture





print

contents

search

Basic Lesions:

Erythematous Macule; Scales

Causes: None specific

picture

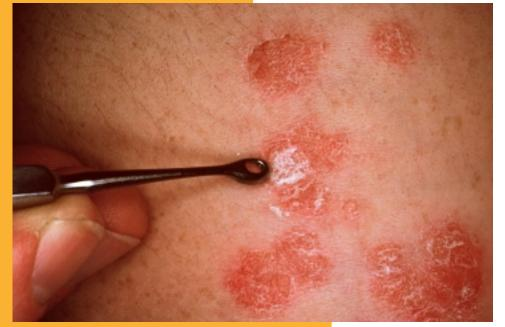

Psoriasis vulgaris continued Characteristic clinical symptoms

Patches resemble candle wax. **>**



print

Basic Lesions:

Causes:

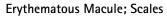

None specific



search

contents

Þ

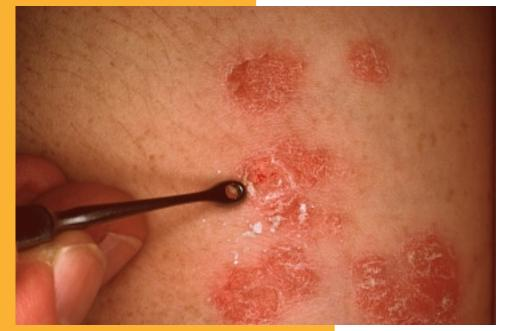

Psoriasis vulgaris continued Characteristic clinical symptoms

Patches are bleeding after curettage.

picture



contents



print

Basic Lesions:

Erythematous Macule; Scales

Causes: None specific

last screen viewed back next

search

continued

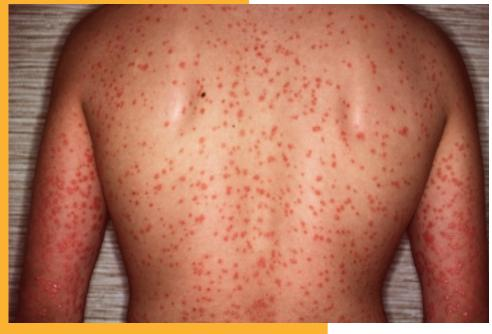

Psoriasis vulgaris Guttate psoriasis

Guttate psoriasis consists of innumerable small scaly erythematous patches, a few millimetres across, which in the present case are distributed all over the skin.

Basic Lesions:

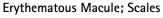





print

Causes:

None specific

last screen viewed back

next

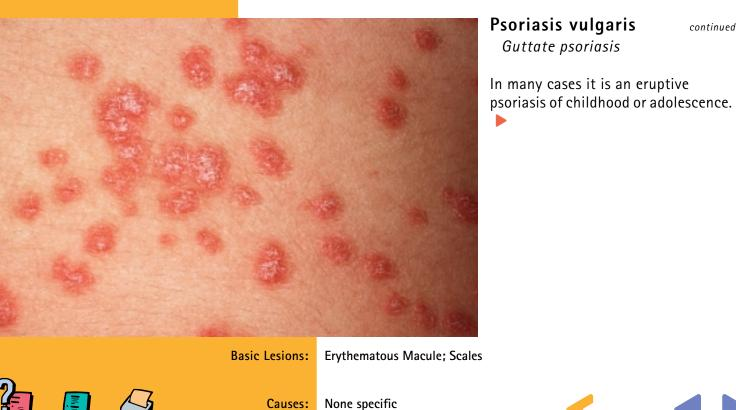

Psoriasis vulgaris Guttate psoriasis

continued

In many cases it is an eruptive

last screen viewed

next

back

search

contents

print

None specific

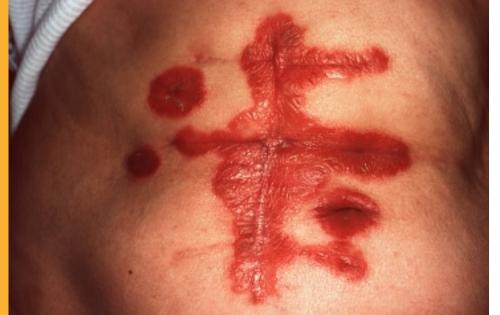

Psoriasis vulgaris

continued

Koebner's phenomenon (isomorphic reaction)

Psoriatic lesions appear around a surgical scar.

Basic Lesions:

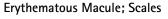



print

search

contents

Mechanical Factors Causes:

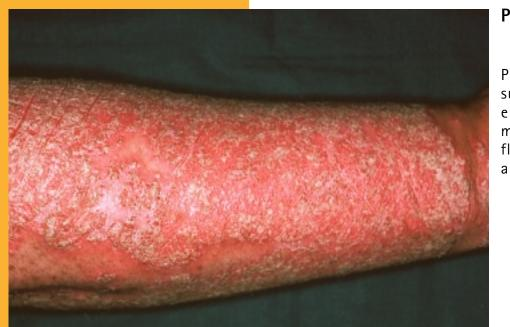

Psoriasis vulgaris Body

Pustular psoriasis of the flexor surface of the forearm. Large erythematous patch with distinct margins, strewn with a scatter of flattened yellowish-white pustules arranged in confluent clusters. 🕨

Basic Lesions:

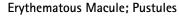





search contents print

None specific Causes:

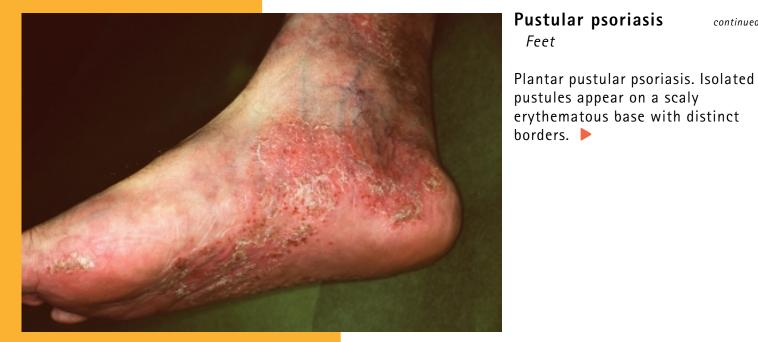

Pustular psoriasis Feet

continued



back

search



print contents

Basic Lesions: Erythematous Macule; Pustules; Scales

> Causes: None specific

last screen viewed

next

continued

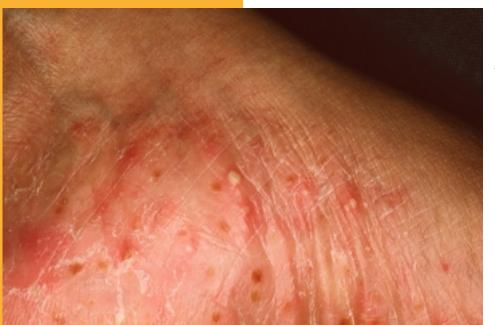

Pustular psoriasis Feet

The most recent yellowish-white pustules are slightly raised, whereas the older pustules are brown and embedded in the horny layer of the epidermis.

Basic Lesions:

Erythematous Macule; Pustules; Scales



None specific Causes:

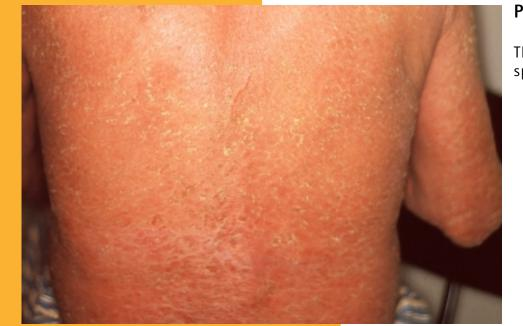

Psoriatic erythroderma

The erythrodermic psoriasis has spread all over the body. **>**

Basic Lesions:

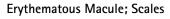





print

Causes: None specific last screen viewed back next

search

contents



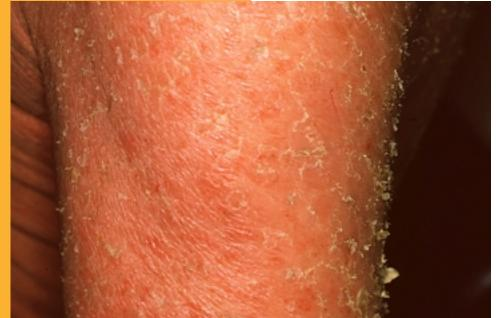

Psoriatic erythroderma continued

The erythrodermic psoriasis has spread all over the body without intervals of healthy skin.



Basic Lesions:

Causes:

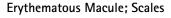

None specific



next

Psoriasis Particular local forms

10.2 Particular local forms

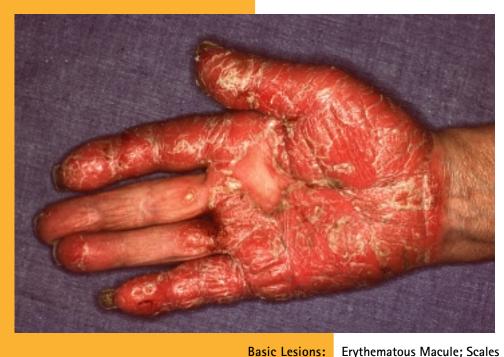

Palmoplantar psoriasis

page: 218

Palmar psoriasis. Scaly erythematous patches with distinctly rounded contours. The covering scales are thick and nacreous.





print

contents

search

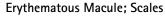

None specific Causes:

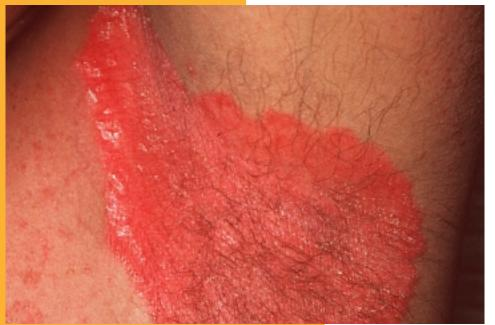

Flexural psoriasis

Inverse psoriasis of an axilla. The psoriatic eruption consists of a continuous plaque which is bright red, shiny, smooth, and not very scaly, with a well-circumscribed margin.

Basic Lesions:

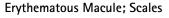



Causes:

None specific

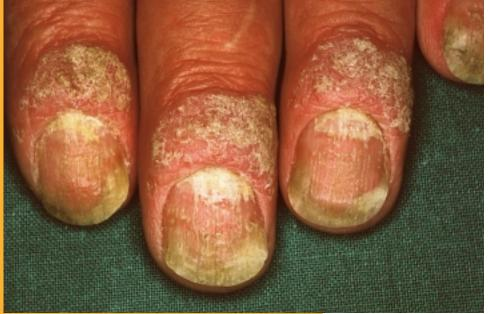

Psoriasis of the nails

The picture, which is very complete, includes distal onycholysis with yellow coloration, cup-shaped depressions in the central area, and advanced disintegration of the nail plate in the proximal area. In addition, classical psoriatic lesions have invaded the whole of the nail fold.

print

search

contents

Basic Lesions:

None specific Causes:

Erythematous Macule; Scales



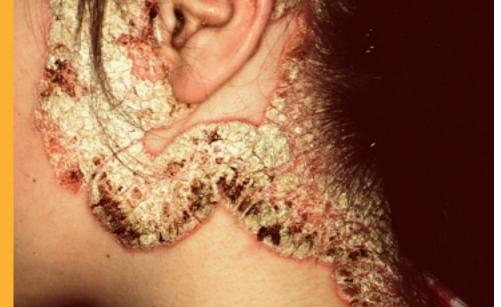

Psoriasis of the scalp

The round, scaly erythematous patches spread beyond the hairline to invade the cervical region.



Basic Lesions:

Causes:



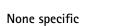



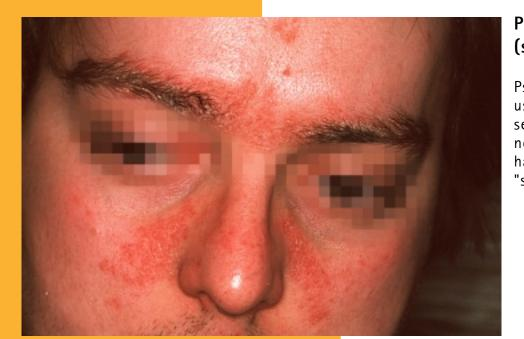

Psoriasis of the face (seborrhoeic psoriasis)

Psoriasis of the face is rare and is usually found predominantly in the seborrhoeic regions: wings of the nose, area between the eyebrows, hairline. It is often called "seborrhoeic psoriasis".

Basic Lesions:

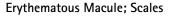





None specific Causes:

last screen viewed back next

search



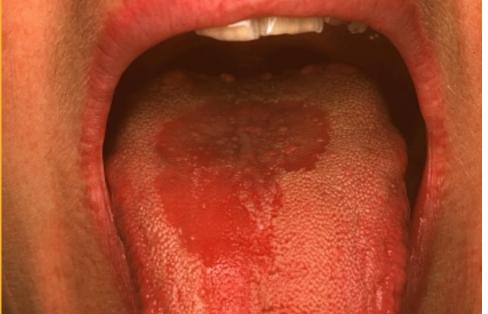

Mucosal psoriasis

1. Psoriasis of the tongue

Erythematous and slightly glazed plaques with distinct margins, scattered over the upper surface of the tongue. The picture is quite similar to that described by the term geographical tongue (or benign migratory glossitis or lingual erythema migrans). 🕨

Basic Lesions:

Causes:

Erythematous Macule





contents

None specific

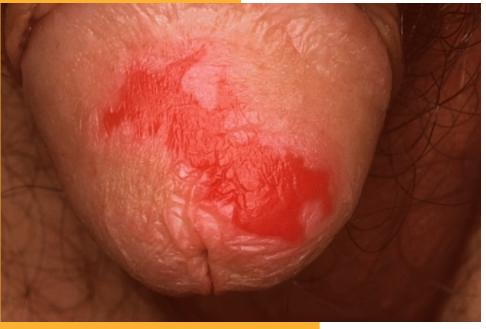

Mucosal psoriasis continued 2. Psoriasis of the glans penis

Large red and well-circumscribed plaques, neither infiltrated nor scaly, with a chronic course. They present problems of differential diagnosis, as they have to be distinguished from balanitis of other origins.

Basic Lesions:

Erythematous Macule





print

Causes:

None specific

